Visual LATI-H Classification

Lower Abdominal Transverse Incision Hernias (LATI-H) Zanellato's Classification

Type 1



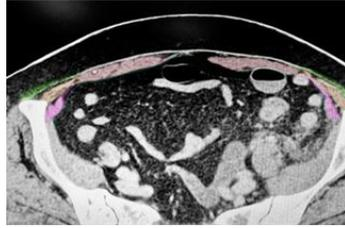

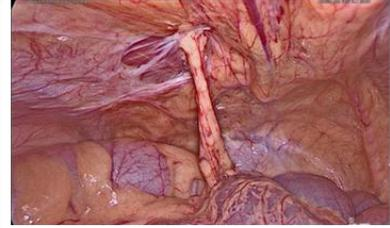

Type 2



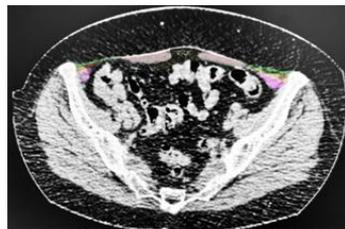

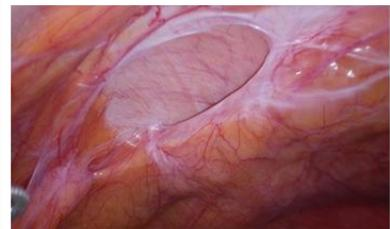

Type 3



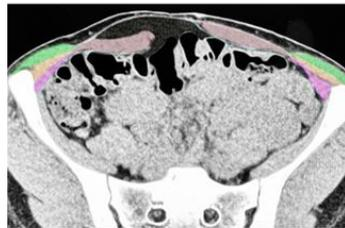

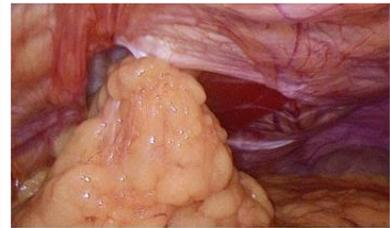

Type 4



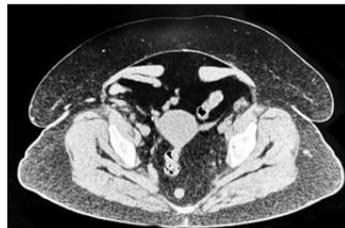

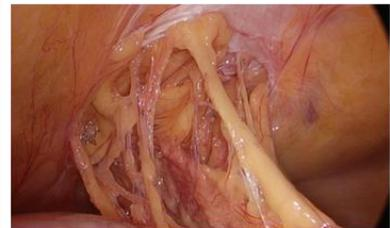

Type 5



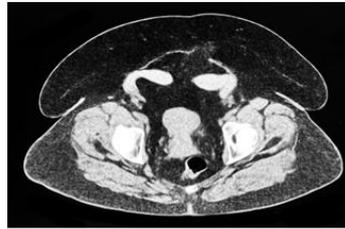

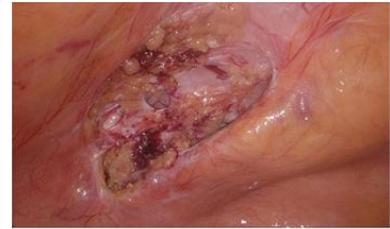

Type 6



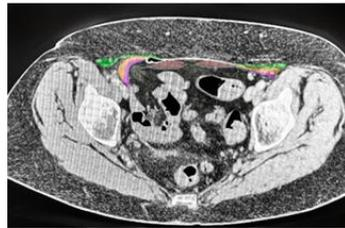

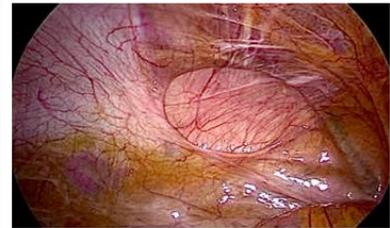

LATI-H Classification Table

Zanellato Type	Description
1	Lack of posterior layer but no defect between rectus
2	Defect between rectus abdominis with hernia only between rectus
3	Defect between rectus abdominis with herniation between the anterior rectus fascia and muscle unilaterally
4 As for type 3, but bilateral	Defect between rectus abdominis with herniation between the anterior rectus fascia and muscle bilaterally
5	Any grade with a small defect in anterior rectus sheath
6	Lateral damage to spigelian line